# Hobnail Hemangioma

# Pearls



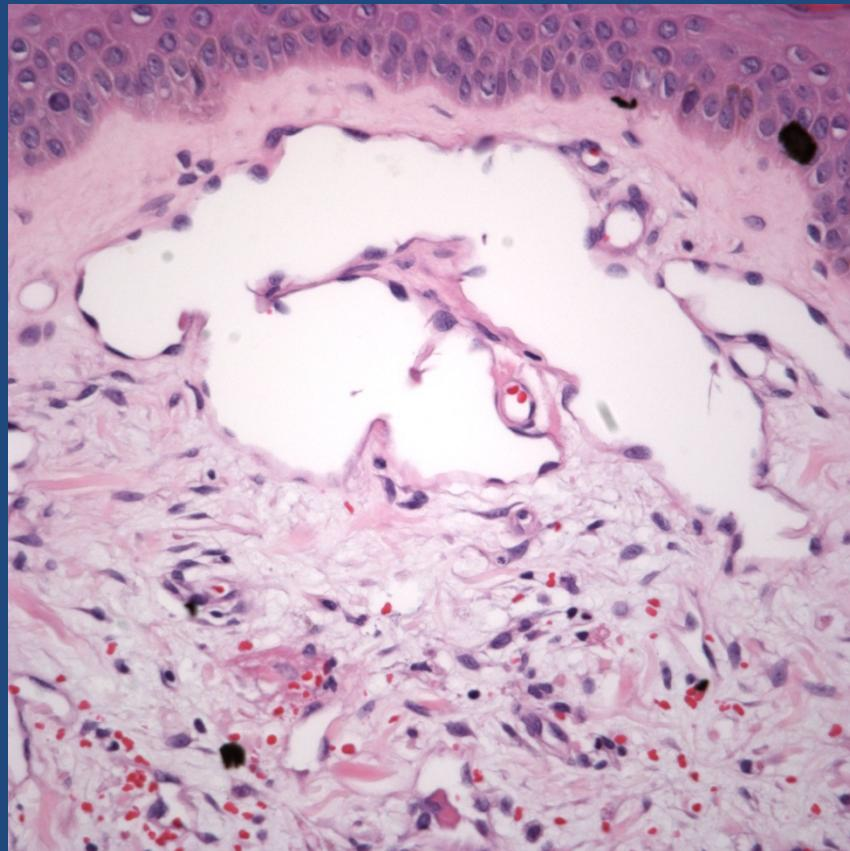

- Ectatic vascular spaces lined by hobnail endothelial cells
- May overlie collection of spindled cells with capillary-sized vessels and extravasated rbc's with hemosiderin
- Some cases associated with the clinical targetoid hemosiderotic hemangioma